

Radiological Society of North America Expert Consensus Statement on Reporting Chest CT Findings Related to COVID-19. Endorsed by the Society of Thoracic Radiology, the American College of Radiology, and RSNA.

Scott Simpson DO*¹, Fernando U. Kay MD PhD*², Suhny Abbara MD², Sanjeev Bhalla MD³, Jonathan H. Chung MD⁴, Michael Chung MD⁵, Travis S. Henry MD⁶, Jeffrey P. Kanne MD⁷, Seth Kligerman MD⁸, Jane P. Ko MD⁹, Harold Litt MD PhD¹

- 1. Department of Radiology, Perelman School of Medicine of the University of Pennsylvania, 3400 Spruce Street, Philadelphia, PA 19104**
- 2. University of Texas Southwestern Medical Center, 5323 Harry Hines Blvd, Dallas, TX, 75390**
- 3. Mallinckrodt Institute of Radiology, Washington University School of Medicine, 510 South Kingshighway, St. Louis, MO 63110**
- 4. Department of Radiology, University of Chicago Medicine. 5841 S. Maryland Avenue; Chicago, IL 60637**
- 5. Department of Diagnostic, Molecular and Interventional Radiology, Icahn School of Medicine at Mount Sinai, 1468 Madison Avenue, New York, NY 10029**
- 6. Department of Radiology and Biomedical Imaging, University of California San Francisco, 505 Parnassus Ave, M-396, San Francisco, CA 94143**
- 7. Department of Radiology, University of Wisconsin School of Medicine and Public Health. 600 Highland Ave MC 3252, Madison WI 53792-3252**
- 8. Department of Radiology, University of California San Diego. 200 W Arbor Dr, San Diego, CA 92103**
- 9. Department of Radiology, New York University Langone Health, 660 First Avenue, New York, NY 10016**

***Co-first authors**

**Corresponding author: Harold Litt, MD, Department of Radiology, Perelman School of Medicine of the University of Pennsylvania, 3400 Spruce Street, Philadelphia, PA 19104.
E-mail: harold.litt@uphs.upenn.edu**

Abstract:

Routine screening CT for the identification of COVID-19 pneumonia is currently not recommended by most radiology societies. However, the number of CTs performed in persons under investigation (PUI) for COVID-19 has increased. We also anticipate that some patients will have incidentally detected findings that could be attributable to COVID-19 pneumonia, requiring radiologists to decide whether or not to mention COVID-19 specifically as a differential diagnostic possibility. We aim to provide guidance to radiologists in reporting CT findings potentially attributable to COVID-19 pneumonia, including standardized language to reduce reporting variability when addressing the possibility of COVID-19. When typical or indeterminate features of COVID-19 pneumonia are present in endemic areas as an *incidental* finding, we recommend contacting the referring providers to discuss the likelihood of viral infection. These incidental findings do not necessarily need to be reported as COVID-19 pneumonia. In this setting, using the term “viral pneumonia” can be a reasonable and inclusive alternative. However, if one opts to use the term "COVID-19" in the incidental setting, consider the provided standardized reporting language. In addition, practice patterns may vary, and this document is meant to serve as a guide. Consultation with clinical colleagues at each institution is suggested to establish a consensus reporting approach. The goal of this expert consensus is to help radiologists recognize findings of COVID-19 pneumonia and aid their communication with other healthcare providers, assisting management of patients during this pandemic.

Introduction:

Coronavirus disease 2019 (COVID-19) (1), caused by severe acute respiratory syndrome coronavirus 2 (SARS-CoV-2) (2), has become increasingly prevalent worldwide, reaching a pandemic stage in March 2020 (3). While most radiology professional organizations and societies have recommended against performing screening computed tomography (CT) for the identification of COVID-19 (4,5), the number of CTs performed in persons under investigation (PUI) for COVID-19 may increase. We also anticipate that patients will have incidental lung findings on CT obtained for unrelated reasons that could be attributable to COVID-19.

Several recent publications have described CT imaging features of COVID-19, the evolution of these features over time, and the performance of radiologists in distinguishing COVID-19 from other viral infections (6-10). These studies have shown that COVID-19 often produces a CT pattern resembling organizing pneumonia, notably peripheral ground-glass opacities (GGO) and nodular or mass-like GGO that are often bilateral and multilobar (11). However, additional imaging findings have also been reported including linear, curvilinear or perilobular opacities, consolidation, and diffuse GGO, which can mimic several disease processes including other infections, inhalational exposures, and drug toxicities (12-15).

COVID-19 pneumonia has a high mortality rate in some populations, including the elderly and those with diabetes, hypertension, and other comorbidities (16-18), and is spreading rapidly and sustainably in the community (19). As a result, including “COVID-19” in a radiology report could trigger a cascade of events including infection control measures and anxiety for both the managing provider and the patient. This potentially can complicate interpretations, as CT imaging features can overlap significantly with other causes of acute lung injury and organizing pneumonia (20). Standardized COVID-19 reporting language will improve communication with referring providers and has the potential to enhance efficiency and aid in management of patients during this pandemic.

This document aims to provide guidance to radiologists reporting CT findings potentially attributable to COVID-19 pneumonia in both PUI and when discovered incidentally. The potential role of CT in COVID-19; parameters for structured reporting; and the pros, cons, and limitations of adopting this strategy are discussed. In addition, practice patterns may vary by institution, and this document is meant to serve as a guide. If a radiologist, in accordance with one’s respective institutional procedures, chooses to mention COVID-19 specifically in CT reports, this standard framework can be adopted accordingly. Consultation with clinical colleagues at each institution is suggested to establish an agreed upon approach, which may evolve over time and be dependent upon the prevalence of the disease in the local population and other factors.

Chest CT in COVID-19 infection:

CT Imaging Features:

Several papers have found that COVID-19 typically presents with GGO with or without consolidation in a peripheral, posterior, and diffuse or lower lung zone distribution (6-11). GGO has also been frequently reported to have round morphology or a “crazy paving” pattern (6,8). However, a significant portion of cases have opacities without a clear or specific distribution (8). A predominant perihilar pattern was not reported (8). Bronchial wall thickening, mucoid impactions, and nodules (“tree-in-bud” and centrilobular) seen commonly in infections, are not typically observed (8). Lymphadenopathy and pleural effusion have been rarely reported (6, 21).

The frequency of imaging findings also depends on when infected patients are imaged. A slight majority of patients had a negative CT during the first two days after symptom onset with GGO usually developing between day 0 and 4 after symptom onset and peaking at 6-13 days (8,9,22-24). Therefore, a negative CT should not be used to exclude the possibility of COVID-19, particularly early in the disease. Later in the course of the disease, the frequency of consolidation increases as does the likelihood of seeing a reverse halo or atoll sign, typically absent near the time of symptom onset (8). Available evidence regarding these CT findings is limited, and new patterns of pulmonary involvement may eventually be reported (25).

Diagnostic CT Performance and Screening:

Chest CT findings can precede positivity on reverse transcriptase polymerase chain reaction testing (RT-PCR). Early reports of RT-PCR sensitivity vary considerably, ranging from 42% to 71% (26, 27), and an initially negative RT-PCR may take up to 4 days to convert in a patient with COVID-19 (26). The reported sensitivities and specificities of CT for COVID-19 vary widely (60 to 98% and 25% to 53%, respectively) (26-29), likely due to the retrospective nature of the currently published studies, including lack of strict diagnostic criteria for imaging and procedural differences for confirming infection. The positive and negative predictive value of chest CT for COVID-19 are estimated at 92% and 42%, respectively, in a population with high pretest probability for the disease (e.g., 85% prevalence by RT-PCR) (27). The relatively low negative predictive value suggests that CT may not be valuable as a screening test for COVID-19 at least in earlier stages of the disease.

Literature comparing individual CT features of COVID-19 or radiologists’ performance in correctly choosing COVID-19 as a first choice diagnosis on imaging is limited. In one study, six of seven radiologists demonstrated 93-100% specificity in correctly distinguishing CT features of COVID-19 from other viral infections (10). A peripheral distribution of GGO was found to correctly distinguish COVID-19 from other viral causes 63-80% of the time. However, the authors did not include high numbers of influenza-A or any noninfectious causes such as drug reaction, which could degrade radiologists’ performance.

Viral Testing- Implications for CT:

In reviewing CT publications on COVID-19, it is important to consider the accuracy of the laboratory viral testing used. This applies both to the collection method and the laboratory testing method (30), as many articles published on chest CT do not specify the sample

collection or RT-PCR method used (31). With respect to collection method, bronchoalveolar lavage fluid (BALF) testing is the most sensitive, but not for general use given the invasive nature of fluid collection, and because it is an aerosol generating procedure that could place health care workers at greater risk . Sputum and nasopharyngeal swab collection are considered equivalent in sensitivity, while throat swab testing is less sensitive. As viral pneumonias typically do not result in production of purulent sputum, nasopharyngeal swab is the preferred method for sample collection (31). As an example, in a recently published series of 1070 patients, the majority of samples collected were throat swabs, and throat swabs detected only approximately half of the positive cases that were detected by nasal swabs (32).

Rapid antigen tests are fast, but have poor sensitivity. While RT-PCR is the most accurate, not all tests are equivalent. Eleven different RT-PCR tests were approved for use in China between January 26 and March 12, 2020, with varying levels of sensitivity. In a report of CT findings in 1014 patients (26), with 59% having a positive RT-PCR and 88% having a positive chest CT, the method of swab collection was not described. Two different RT-PCR tests were used, one of which does not appear on the list of approved tests, and the other approved for use in nasal, throat and sputum collection. The sensitivity of tests approved for use in the USA is high, with emergency use authorizations available on the website of the US Food & Drug Administration (33).

Structured Reporting:

Rationale and Use:

The goal of structured reporting in the setting of COVID-19 pneumonia is to help radiologists recognize the findings seen, decrease reporting variability, reduce uncertainty in reporting findings potentially attributable to this infection, and enhance the referring provider's understanding of those radiological findings, thereby allowing better integration into clinical decision making. While we do not currently recommend the use of CT screening for COVID-19 pneumonia , we suggest using a standardized language when specifically asked to address whether or not findings of COVID-19 pneumonia may be present on CT and propose language that could be placed in the impression of the report.

How to report incidentally discovered features potentially attributable to COVID-19 pneumonia is more complex. When typical features of COVID-19 pneumonia are present in an endemic area as an *incidental* finding, we recommend direct communication with the referring provider to discuss the likelihood of viral infection and to try to reach consensus. As always, radiologists should follow the ACR Practice Parameter for Communication of Diagnostic Imaging Findings (34). These incidental findings do not necessarily need to be reported as COVID-19 pneumonia, with "viral pneumonia" as a reasonable and inclusive alternative. However, if consensus is reached, and COVID-19 is mentioned as a potential diagnosis in the radiology report, we suggest using the provided standardized reporting language. Additionally, staff at the site performing the exam should be notified to initiate standard operating procedures (SOP) for potential exposure.

It should be noted that viral pneumonias have a wide variety of imaging manifestations, some of which are atypical or less common in COVID-19 such as tree-in-bud opacities and other small nodules, bronchial wall thickening, and bronchial mucus plugs (12). Thus, the term “viral pneumonia” encompasses a range of imaging findings some of which are not typical for COVID-19. It is also important to describe other lung abnormalities that may be associated with increased morbidity in the setting of COVID-19 such as emphysema and diffuse parenchymal lung disease.

Categories:

We propose four categories for reporting CT imaging findings potentially attributable to COVID-19, each with suggested standardized language (Table 1). The reporting language does not offer an exact likelihood for COVID-19 pneumonia, which depends on several factors including prevalence in a community, exposure, risk factors, and clinical presentation. Rather, the reporting language focuses on CT findings reported in the literature and the typicality of these features in COVID-19 pneumonia rather than other diseases. Included in the reporting language are unique coding identifiers in brackets that can then be used for future data mining.

Typical features are those that are reported in the literature to be frequently and more specifically seen in COVID-19 pneumonia in the current pandemic (10, 11). (Figures 1-4). The principal differential diagnosis includes some viral pneumonias, especially influenza, and acute lung injury patterns, particularly organizing pneumonia, either secondary, such as from drug toxicity and connective tissue disease, or idiopathic.

Indeterminate features are those that have been reported in COVID-19 pneumonia but are not specific enough to arrive at a relatively confident radiological diagnosis. An example would be diffuse GGO without a clear distribution (Figures 5,6). This finding is common in COVID-19 pneumonia but occurs in a wide variety of diseases such as acute hypersensitivity pneumonitis, *Pneumocystis* infection, and diffuse alveolar hemorrhage, which are difficult to distinguish by imaging alone.

Atypical features are those that are reported to be uncommon or not occurring in COVID-19 pneumonia and are more typical of other diseases such as lobar or segmental consolidation in the setting of a bacterial pneumonia, cavitation from necrotizing pneumonia, and tree-in-bud opacities with centrilobular nodules, as can occur with a variety of community acquired infections and aspiration (Figures 7-9).

Negative for pneumonia implies that there are no parenchymal abnormalities that could be attributable to infection. Specifically, GGO and consolidation are absent. Importantly, there may be no findings on CT early in COVID-19. Conversely, CT has been reported to be more sensitive than RT-PCR earlier in the course of the disease (29), although this result may change with local RT-PCR test characteristics.

Pros, Cons, and Limitations of Standardized Reporting:

There are compelling arguments both for and against the use of standardized reporting language in describing CT findings potentially attributable to COVID-19 (Table 2). This project largely stemmed from the expectation that despite most current professional guidelines recommending against the routine use of screening CT for COVID-19, CT may be requested for potential assistance in diagnosis and management, particularly if RT-PCR is not readily available.

Pros:

Without expert consensus, radiologists may be left with uncertainty as to how to convey the presence, absence, or likelihood of COVID-19 when confronted with this as a specific indication or as an incidental finding. Standardized reporting can provide guidance and confidence to radiologists as well as increased clarity to providers through reduced reporting variability. Providing unique identifiers for each category facilitates mining data for future educational, research, and quality improvement. In addition, standardized radiology reports combined with clinical assessment may enable future care pathways to determine which patients may preferentially undergo RT-PCR should testing capacity be exceeded. Initial RT-PCR testing may also be negative, and typical imaging findings may encourage repeat testing.

Cons:

The true sensitivity and specificity of CT for COVID-19 remains relatively unknown. One study showed that radiologists identified COVID-19 versus other viral pneumonias correctly 60-83% of the time based on typical CT imaging features (10). However, the results of this study must be evaluated cautiously as all of the COVID-19 cases came from one country (China) and most of the control cases from a single institution in another country (USA). Additionally, this moderate level of distinction may be reduced in clinical practice as the control cases included a low proportion of influenza-A, which is the major viral pneumonia that must be differentiated from COVID-19 during the winter and spring months across the northern hemisphere. Reporting “atypical features” may result in false negative cases, and the risk of missing COVID-19 can have broad implications. Ordering providers may also feel that having “COVID-19” or “coronavirus” documented in a radiology report constrains their clinical decision making and treatment options. This concern is less relevant in PUIs, as clinical suspicion already exists. However, difficulties may arise in patients with findings suggestive of COVID-19 that are incidentally detected. Direct communication with the referring provider about the likelihood of COVID-19 is recommended to avoid surprising providers and patients. We again emphasize that as an incidental finding, particularly with indeterminate or atypical features, “viral pneumonia” may be preferable to “COVID-19” or “coronavirus”.

Limitations:

We anticipate cases with mixed imaging findings, that is, those that have both typical and atypical imaging features for COVID-19. Recent analysis suggests that over 20% of patients with COVID-19 may have coexistent infections complicating the categorization of imaging observations (35). The radiologist will have to determine whether or not these findings are part of the same process or are unrelated. For example, a hospitalized patient undergoing chest CT for fever could have lower lobe tree-in-bud opacities as well as peripheral GGO, which could reflect aspiration superimposed on viral pneumonia. It is also possible that atypical features

such as lobar consolidation may reflect a secondary bacterial pneumonia even in patients who test positive for COVID-19. Available evidence is still limited concerning the appearance of COVID-19 in the presence of secondary disease processes such as coexistent infections and aspiration. In scenarios such as these, discussion with the treating team would be prudent.

Imaging appearances in the standardized reporting language are based upon available literature at the time of writing in March 2020, noting the retrospective nature of many reports, including biases related to patient selection in cohort studies, examination timing, and other potential confounders. As radiologists' experience with COVID-19 increases, our categorization of these findings as typical, indeterminate, or atypical may evolve.

Conclusions

We propose four categories for the suggested standardized CT reporting language of COVID-19 based on current literature and expert consensus. We acknowledge that for patients with unexpected findings that could be attributed to COVID-19, the matter is complex and that "viral pneumonia" is a reasonable alternative. As always, radiologists should follow the ACR Practice Parameters for Communication of Diagnostic Imaging Findings. If COVID-19 is a potential incidental diagnosis, staff at the site performing the exam should be notified to initiate SOP for potential exposure. We also acknowledge that practice patterns vary and this document is intended to provide guidance. If a radiologist chooses to mention COVID-19 in CT reports, this is a standard framework that can be adopted. Consensus between local imaging and clinical providers is essential to establish an agreed-upon approach.

At this time, CT screening for the detection of COVID-19 is not recommended by most radiological societies. However, we anticipate that the use of CT in clinical management as well as incidental findings potentially attributable to COVID-19 will evolve. We believe it important to provide radiologists and referring providers guidance and confidence in reporting these findings and a more consistent framework to improve clarity. Clear and frequent communication among health care providers, including radiologists, is imperative to improving patient care during this pandemic.

Acknowledgements

We gratefully acknowledge colleagues who contributed to the development of these guidelines.

University of Pennsylvania: Ana Kolansky MD, Maya Galperin-Aizenberg MD, Eduardo Barbosa MD

University of Texas Southwestern Medical Center: Neil M. Rofsky MD, Cecelia Brewington MD, Travis Browning MD, Eric Zeikus MD.

Washington University: Constantine Raptis, MD, Andrew Bierhals, MD

University of Chicago: Steven M. Montner, MD

Mount Sinai: Corey Eber MD, Bradley N. Delman MD, Adam Bernheim MD, Adam Jacobi MD

University of California San Francisco: Brett Elicker MD, Michael Hope MD, Kimberly Kallianos MD, Karen Ordovas MD, Brian Haas MD, Thienkhai Vu MD

University of Wisconsin School of Medicine and Public Health: M. Daniela Martin, M.D.

NYU Langone Health: William Moore, MD

University of Michigan: Ella Kazerooni, MD

References

1. Naming the coronavirus disease (COVID-19) and the virus that causes it. [https://www.who.int/emergencies/diseases/novel-coronavirus-2019/technical-guidance/naming-the-coronavirus-disease-\(covid-2019\)-and-the-virus-that-causes-it](https://www.who.int/emergencies/diseases/novel-coronavirus-2019/technical-guidance/naming-the-coronavirus-disease-(covid-2019)-and-the-virus-that-causes-it) (Accessed 03/22/2020).
2. Gorbalenya AE, Baker SC, Baric RS, et al. Severe acute respiratory syndrome-related coronavirus: The species and its viruses – a statement of the Coronavirus Study Group. <https://doi.org/10.1101/2020.02.07.937862> doi: bioRxiv preprint
3. WHO Director-General's opening remarks at the media briefing on COVID-19 - 11 March 2020. <https://www.who.int/dg/speeches/detail/who-director-general-s-opening-remarks-at-the-media-briefing-on-covid-19---11-march-2020> (Accessed on 03/22/2020)
4. ACR Recommendations for the use of Chest Radiography and Computed Tomography (CT) for Suspected COVID-19 Infection. <https://www.acr.org/Advocacy-and-Economics/ACR-Position-Statements/Recommendations-for-Chest-Radiography-and-CT-for-Suspected-COVID19-Infection> (Accessed on 03/22/2020).
5. Society of Thoracic Radiology/American Society of Emergency Radiology COVID-19 Position Statement, March 11, 2020. <https://www.acr.org/Advocacy-and-Economics/ACR-Position-Statements/Recommendations-for-Chest-Radiography-and-CT-for-Suspected-COVID19-Infection> (Accessed on 03/22/2020).
6. Chung M, Bernheim A, Mei X, Zhang N, Huang M, Zeng X, Cui J, Xu W, Yang Y, Fayad ZA, Jacobi A, Li K, Li S, Shan H. CT Imaging Features of 2019 Novel Coronavirus (2019-nCoV). *Radiology*. 2020 Apr;295(1):202-207. Doi: 10.1148/radiol.2020200230. Epub 2020 Feb 4. PubMed PMID: 32017661.
7. Kong W. and Agarwal P. Chest Imaging Appearance of COVID-19 Infection. *Radiology Cardiothoracic Imaging* 2020 February 13 (published online), doi: 10.1148/ryct.2020200028.
8. Bernheim A, Mei X, Huang M, Yang Y, Fayad ZA, Zhang N, Diao K, Lin B, Zhu X, Li K, Li S, Shan H, Jacobi A, Chung M. Chest CT Findings in Coronavirus Disease-19 (COVID-19): Relationship to Duration of Infection. *Radiology*. 2020 Feb 20:200463. doi: 10.1148/radiol.2020200463. [Epub ahead of print] PubMed PMID: 32077789.
9. Pan F, Ye T, Sun P, Gui S, Liang B, Li L, Zheng D, Wang J, Hesketh RL, Yang L, Zheng C. Time Course of Lung Changes On Chest CT During Recovery From 2019 Novel Coronavirus (COVID-19) Pneumonia. *Radiology*. 2020 Feb 13:200370. Doi: 10.1148/radiol.2020200370. [Epub ahead of print] PubMed PMID: 32053470.
10. Bai HX, Hsieh B, Xiong Z, Halsey K, Choi JW, Tran TML, Pan I, Shi LB, Wang DC, Mei J, Jiang XL, Zeng QH, Eglin TK, Hu PF, Agarwal S, Xie F, Li S, Healey T, Atalay MK, Liao WH. Performance of radiologists in differentiating COVID-19 from viral pneumonia on chest CT. *Radiology*. 2020 Mar 10:200823. Doi: 10.1148/radiol.2020200823. [Epub ahead of print] PubMed PMID: 32155105.
11. Salehi S, Abedi A, Balakrishnan S, Gholamrezanezhad A. Coronavirus Disease 2019 (COVID-19): A Systematic Review of Imaging Findings in 919 Patients. *AJR Am J Roentgenol*. 2020 Mar 14:1-7. doi: 10.2214/AJR.20.23034. [Epub ahead of print] PubMed PMID: 32174129.

12. Franquet T. Imaging of pulmonary viral pneumonia. *Radiology*. 2011 Jul;260(1):18-39. doi: 10.1148/radiol.11092149. PubMed PMID: 21697307.
13. Kligerman S, Raptis C, Larsen B, Henry TS, Caporale A, Tazelaar H, Schiebler ML, Wehrli FW, Klein JS, Kanne J. Radiologic, Pathologic, Clinical, and Physiologic Findings of Electronic Cigarette or Vaping Product Use-associated Lung Injury (EVALI): Evolving Knowledge and Remaining Questions. *Radiology*. 2020 Mar;294(3):491-505. doi: 10.1148/radiol.2020192585. Epub 2020 Jan 28. PubMed PMID: 31990264.
14. Ellis SJ, Cleverley JR, Müller NL. Drug-induced lung disease: high-resolution CT findings. *AJR Am J Roentgenol*. 2000 Oct;175(4):1019-24. PubMed PMID: 11000156.
15. Nishino M, Hatabu H, Hodi FS. Imaging of Cancer Immunotherapy: Current Approaches and Future Directions. *Radiology*. 2019 Jan;290(1):9-22. Doi: 10.1148/radiol.2018181349. Epub 2018 Nov 20. Review. PubMed PMID: 30457485; PubMed Central PMCID: PMC6312436.
16. Chen N, Zhou M, Dong X, Qu J, Gong F, Han Y, Qiu Y, Wang J, Liu Y, Wei Y, Xia J, Yu T, Zhang X, Zhang L. Epidemiological and clinical characteristics of 99 cases of 2019 novel coronavirus pneumonia in Wuhan, China: a descriptive study. *Lancet*. 2020 Jan 30. pii: S0140-6736(20)30211-7. doi: 10.1016/S0140-6736(20)30211-7. [Epub ahead of print] PubMed PMID: 32007143.
17. Wang D, Hu B, Hu C, Zhu F, Liu X, Zhang J, Wang B, Xiang H, Cheng Z, Xiong Y, Zhao Y, Li Y, Wang X, Peng Z. Clinical Characteristics of 138 Hospitalized Patients With 2019 Novel Coronavirus-Infected Pneumonia in Wuhan, China. *JAMA*. 2020 Feb 7. doi: 10.1001/jama.2020.1585. [Epub ahead of print] PubMed PMID: 32031570
18. Guan WJ, Ni ZY, Hu Y, Liang WH, Ou CQ, He JX, Liu L, Shan H, Lei CL, Hui DSC, Du B, Li LJ, Zeng G, Yuen KY, Chen RC, Tang CL, Wang T, Chen PY, Xiang J, Li SY, Wang JL, Liang ZJ, Peng YX, Wei L, Liu Y, Hu YH, Peng P, Wang JM, Liu JY, Chen Z, Li G, Zheng ZJ, Qiu SQ, Luo J, Ye CJ, Zhu SY, Zhong NS. Clinical Characteristics of Coronavirus Disease 2019 in China. *N Engl J Med* 2020. doi: 10.1056/NEJMoa2002032
19. Coronavirus Disease 2019 (COVID-19): How It Spreads. <https://www.cdc.gov/coronavirus/2019-ncov/prepare/transmission.html> (Accessed on 03/23/2020).
20. Obadina ET, Torrealba JM, Kanne JP. Acute pulmonary injury: high-resolution CT and histopathological spectrum. *Br J Radiol*. 2013 Jul;86(1027):20120614. Doi: 10.1259/bjr.20120614. Epub 2013 May 9. Review. PubMed PMID: 23659926; PubMed Central PMCID: PMC3922179.
21. Ng M, Lee E, Yang J et al. Imaging profile of the COVID-19 infection: radiologic findings and literature review. *Radiology Cardiothoracic Imaging* 2020 February 13 (Epub ahead of print), doi: 10.1148/ryct.2020200034
22. Wang Y, Dong C, Hu Y, Li C, Ren Q, Zhang X, Shi H, Zhou M. Temporal Changes of CT Findings in 90 Patients with COVID-19 Pneumonia: A Longitudinal Study. *Radiology*. 2020 Mar 19:200843. doi: 10.1148/radiol.2020200843. [Epub ahead of print] PubMed PMID: 32191587.
23. Huang L, Han R, Ai T, Yu P, Kang H, Tao Q, Xia L. Serial Quantitative Chest CT Assessment of COVID-19: Deep-Learning Approach. RYCT-20-0075 in press

24. Song F, Shi N, Shan F, Zhang Z, Shen J, Lu H, Ling Y, Jiang Y, Shi Y. Emerging 2019 Novel Coronavirus (2019-nCoV) Pneumonia. *Radiology*. 2020 Apr;295(1):210-217. doi: 10.1148/radiol.2020200274. Epub 2020 Feb 6. PubMed PMID: 32027573.
25. Ye Z, Zhang Y, Wang Y, Huang Z, Song B. Chest CT manifestations of new coronavirus disease 2019 (COVID-19): a pictorial review. *Eur Radiol* 2020. doi: 10.1007/s00330-020-06801-0
26. Ai T, Yang Z, Hou H, Zhan C, Chen C, Lv W, Tao Q, Sun Z, Xia L. Correlation of Chest CT and RT-PCR Testing in Coronavirus Disease 2019 (COVID-19) in China: A Report of 1014 Cases. *Radiology*. 2020 Feb 26:200642. Doi: 10.1148/radiol.2020200642. [Epub ahead of print] PubMed PMID: 32101510.
27. Wen Z, Chi Y, Zhang L, Liu H, Du K, Li Z, Chen J, Cheng L, Wang D. Coronavirus Disease 2019: Initial Detection on Chest CT in a Retrospective Multicenter Study of 103 Chinese Subjects. RYCT-20-0092, in press
28. Inui S, Fujikawa A, Jitsu M, Kunishima N, Watanabe S, Suzuki Y, Umeda S, Uwabe Y. Chest CT Findings in Cases from the Cruise Ship "Diamond Princess" with Coronavirus Disease 2019 (COVID-19). *Radiology Cardiothoracic Imaging* 2020 Mar 17. doi: 10.1148/ryct.2020200110
29. Fang Y, Zhang H, Xie J, Lin M, Ying L, Pang P, Ji W. Sensitivity of Chest CT for COVID-19: Comparison to RT-PCR. *Radiology*. 2020 Feb 19:200432. doi: 10.1148/radiol.2020200432. [Epub ahead of print] PubMed PMID: 32073353.
30. Loeffelholz MJ, Tang YW. Laboratory Diagnosis of Emerging Human Coronavirus Infections - The State of the Art. *A Emerg Microbes Infect* 2020 Mar 20:1-26. doi: 10.1080/22221751.2020.1745095. [Epub ahead of print] Pubmed PMID:32196430
31. Xie X, Zhong Z, Zhao W, Zheng C, Wang F, Liu J. Chest CT for Typical 2019-nCoV Pneumonia: Relationship to Negative RT-PCR Testing. *Radiology*. Epub: Feb 12 2020 doi: 10.1148/radiol.2020200343
32. Wang W, Xu Y, Gao R, Lu R, Han K, Wu G, Tan W. Detection of SARS-CoV-2 in Different Types of Clinical Specimens. *JAMA* Epub: 2020 Mar 11. doi: 10.1001/jama.2020.378
33. Coronavirus Disease 2019 (COVID-19) Emergency Use Authorizations for Medical Devices, United States Food & Drug Administration <https://www.fda.gov/medical-devices/emergency-situations-medical-devices/emergency-use-authorizations>. (Accessed on March 23, 2020)
34. ACR Practice Parameter for Communication of Diagnostic Imaging Findings. <https://www.acr.org/-/media/ACR/Files/Practice-Parameters/CommunicationDiag.pdf?la=en>. (Accessed on 03/22/2020).
35. Shah N. Higher co-infection rates in COVID19. https://medium.com/p/higher-co-infection-rates-in-covid19-b24965088333?_referrer=twitter&_branch_match_id=768988605686242021. (Accessed on 03/22/2020).
36. Hansell DM, Bankier AA, MacMahon H, McLoud TC, Müller NL, and Remy J. Fleischner Society: Glossary of Terms for Thoracic Imaging. *Radiology* 2008 246:3, 697-722

TABLES:

Proposed Reporting Language for CT Findings Related to COVID-19			
Routine screening CT for diagnosis or exclusion of COVID-19 is currently not recommended by most professional organizations or the US Centers for Disease Control and Prevention			
COVID-19 pneumonia imaging classification	Rationale (6-11)	CT Findings ⁺	Suggested Reporting Language
Typical appearance	Commonly reported imaging features of greater specificity for COVID-19 pneumonia.	<p>Peripheral, bilateral , GGO* with or without consolidation or visible intralobular lines (“crazy-paving”)</p> <p>Multifocal GGO of rounded morphology with or without consolidation or visible intralobular lines (“crazy-paving”)</p> <p>Reverse halo sign or other findings of organizing pneumonia (seen later in the disease)</p>	“Commonly reported imaging features of (COVID-19) pneumonia are present. Other processes such as influenza pneumonia and organizing pneumonia, as can be seen with drug toxicity and connective tissue disease, can cause a similar imaging pattern.” [Cov19Typ]^
Indeterminate appearance	Nonspecific imaging features of COVID-19 pneumonia.	<p>Absence of typical features AND</p> <p>Presence of: Multifocal, diffuse, perihilar, or unilateral GGO with or without consolidation lacking a specific distribution and are non-rounded or non-peripheral.</p> <p>Few very small GGO with a non-rounded and non-peripheral distribution</p>	“Imaging features can be seen with (COVID-19) pneumonia, though are nonspecific and can occur with a variety of infectious and noninfectious processes.” [Cov19Ind]^

Atypical appearance	Uncommonly <i>or</i> not reported features of COVID-19 pneumonia.	Absence of typical or indeterminate features AND Presence of: Isolated lobar or segmental consolidation without GGO Discrete small nodules (centrilobular, “tree-in-bud”) Lung cavitation Smooth interlobular septal thickening with pleural effusion	“Imaging features are atypical or uncommonly reported for (COVID-19) pneumonia. Alternative diagnoses should be considered.” [Cov19Aty]^
Negative for pneumonia	No features of pneumonia	No CT features to suggest pneumonia.	“No CT findings present to indicate pneumonia. (Note: CT may be negative in the early stages of COVID-19.) [Cov19Neg]^
<p>Notes:</p> <ol style="list-style-type: none"> 1. Inclusion in a report of items noted in parenthesis in the Suggested Reporting Language column may depend upon clinical suspicion, local prevalence, patient status as a PUI, and local procedures regarding reporting. 2. CT is not a substitute for RT-PCR, consider testing according to local recommendations and procedures for and availability of RT-PCR <p>*Please see (36) for specific definitions of CT findings *GGO = ground glass opacity. ^Suggested coding for future data mining</p>			

Table 1: Proposed reporting language for CT findings related to COVID-19, including rationale, CT findings and suggested reporting language for each category. Suggested reporting language includes coding of CT findings for data mining. Associated CT findings for each category are based upon available literature at the time of writing in March 2020, noting the retrospective nature of many reports, including biases related to patient selection in cohort studies, examination timing, and other potential confounders.

Pros and Cons of Standardized Reporting for Chest CT Findings Related to COVID-19

Routine screening CT for diagnosis or exclusion of COVID-19 is currently not recommended by most professional organizations or the US Centers for Disease Control and Prevention

Pros	Cons
<ul style="list-style-type: none">● Clinicians may be unsuspecting of COVID-19 in atypical presentations● Initial RT-PCR may be negative, and typical features may encourage repeat confirmatory testing● Standardized reporting language can improve report quality and clarity by ensuring consistent terminology● Reporting data can be used for future teaching, research, clinical quality improvement, and future management pathways	<ul style="list-style-type: none">● The true sensitivity and specificity of chest CT are unknown. Even patients with a normal chest CT or only atypical features may have COVID-19● Clinicians may feel that having “COVID-19” in a report boxes them in and limits their options for patient management● Patients may be apprehensive about having terminology like "COVID-19" or "coronavirus" in their reports and medical records

Table 2: Pros and Cons of Standardized Reporting for Chest CT findings Related to COVID-19.

FIGURES:

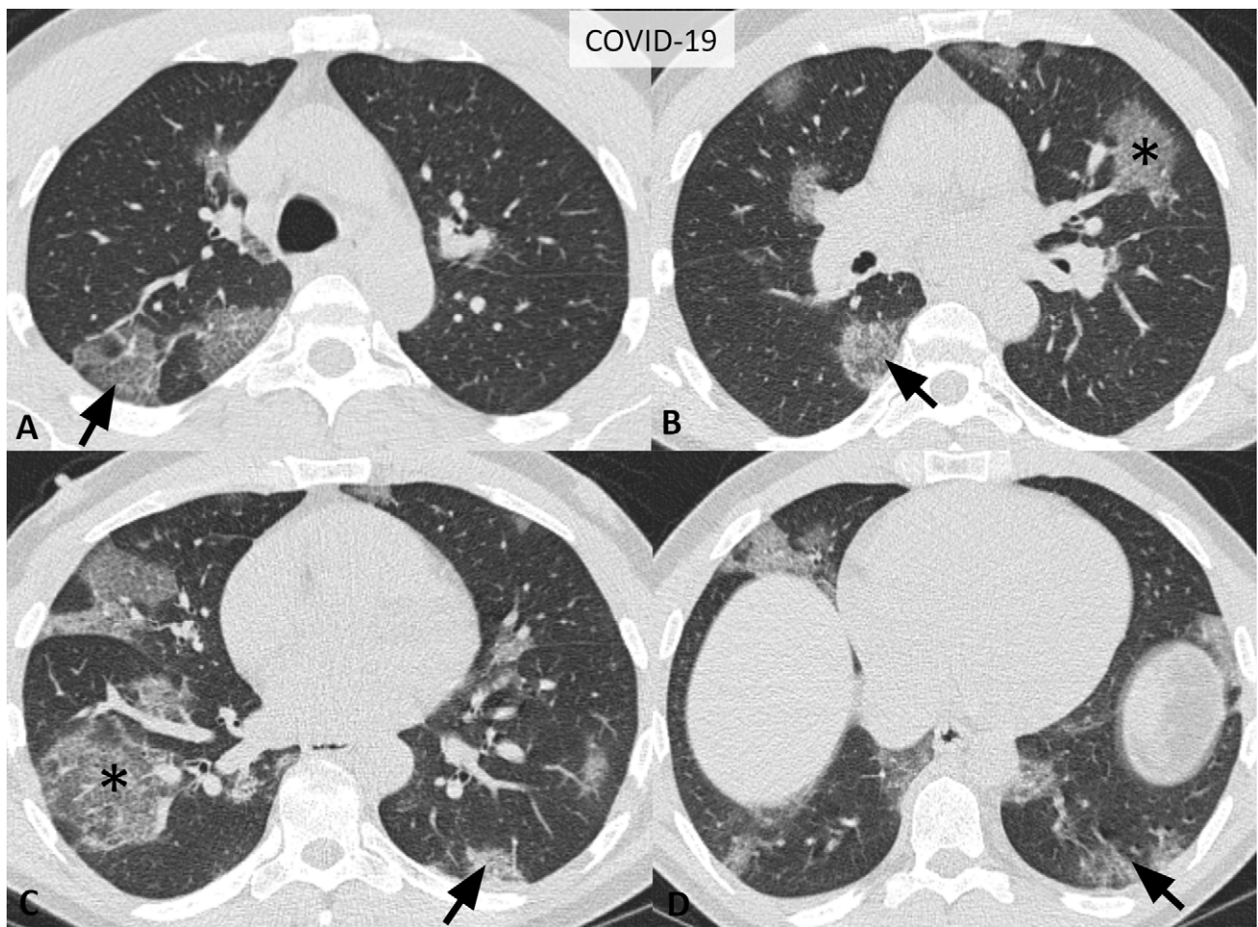

Figure 1: Typical CT imaging features for COVID-19. Unenhanced, thin-section axial images of the lungs in a 52-year-old man with a positive RT-PCR (A-D) show bilateral, multifocal rounded (asterisks) and peripheral GGO (arrows) with superimposed interlobular septal thickening and visible intralobular lines (“crazy-paving”).

Routine screening CT for diagnosis or exclusion of COVID-19 is currently not recommended by most professional organizations or the US Centers for Disease Control and Prevention

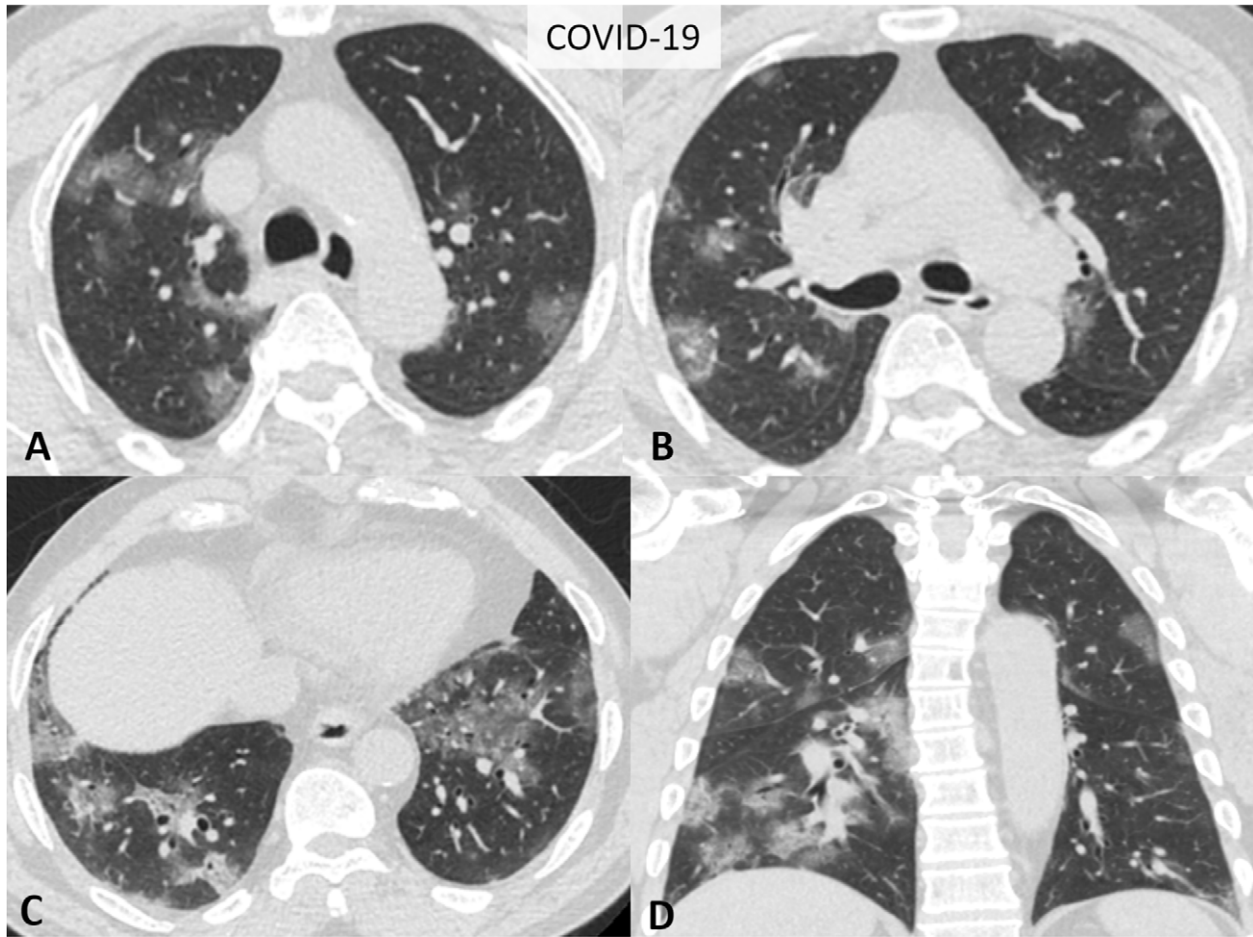

Figure 2: Typical CT imaging features for COVID-19. Unenhanced, thin-section axial (A-C) and coronal multiplanar reformatted (MPR) images (D) of the lungs in a 77-year-old man with a positive RT-PCR show bilateral, multifocal rounded and peripheral GGO.

Routine screening CT for diagnosis or exclusion of COVID-19 is currently not recommended by most professional organizations or the US Centers for Disease Control and Prevention

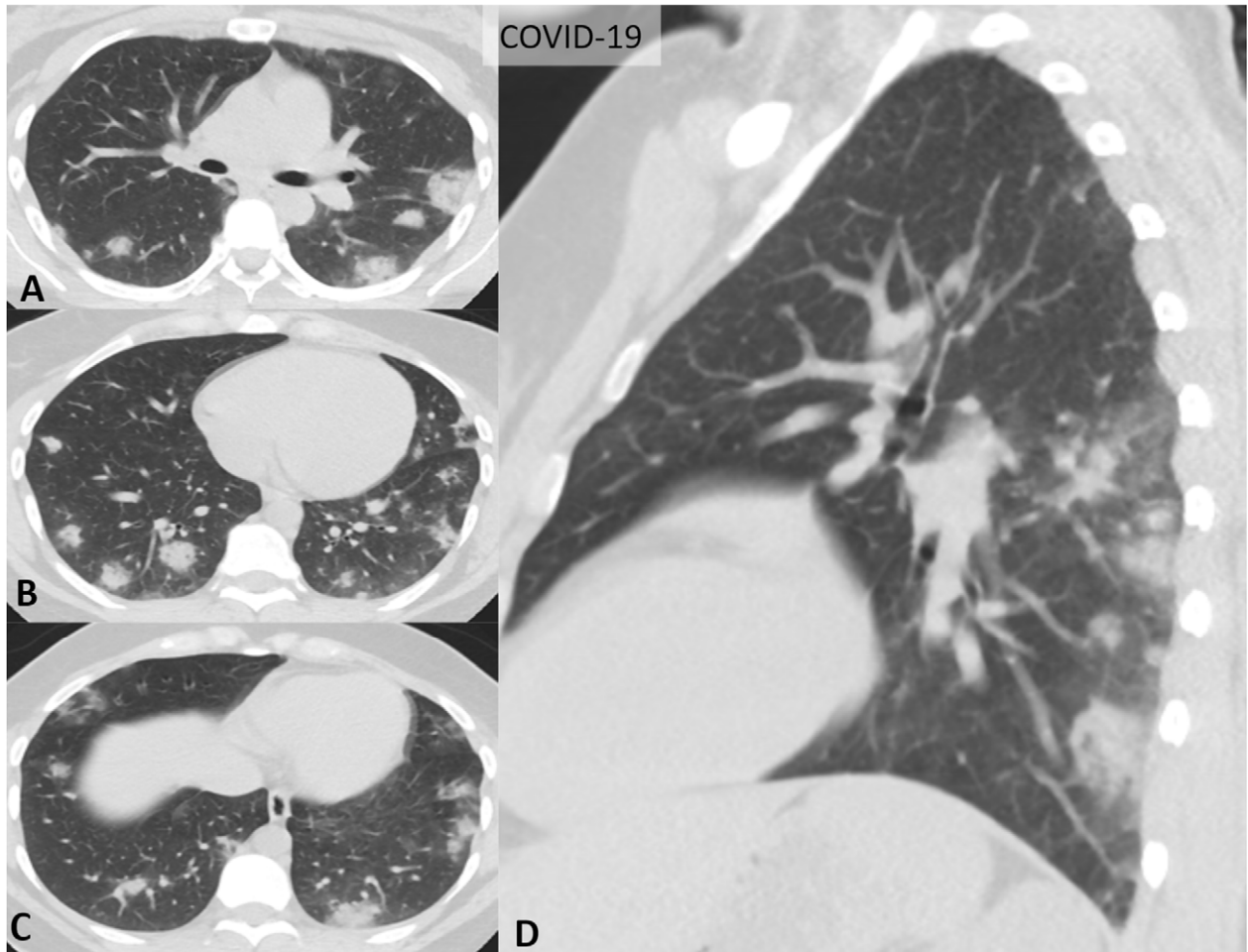

Figure 3: Typical CT imaging features for COVID-19. Unenhanced axial (A-C) and sagittal MPR (D) images of the lungs in a 29-year-old man with a positive RT-PCR show multiple bilateral, rounded consolidations with surrounding GGO.

Routine screening CT for diagnosis or exclusion of COVID-19 is currently not recommended by most professional organizations or the US Centers for Disease Control and Prevention.

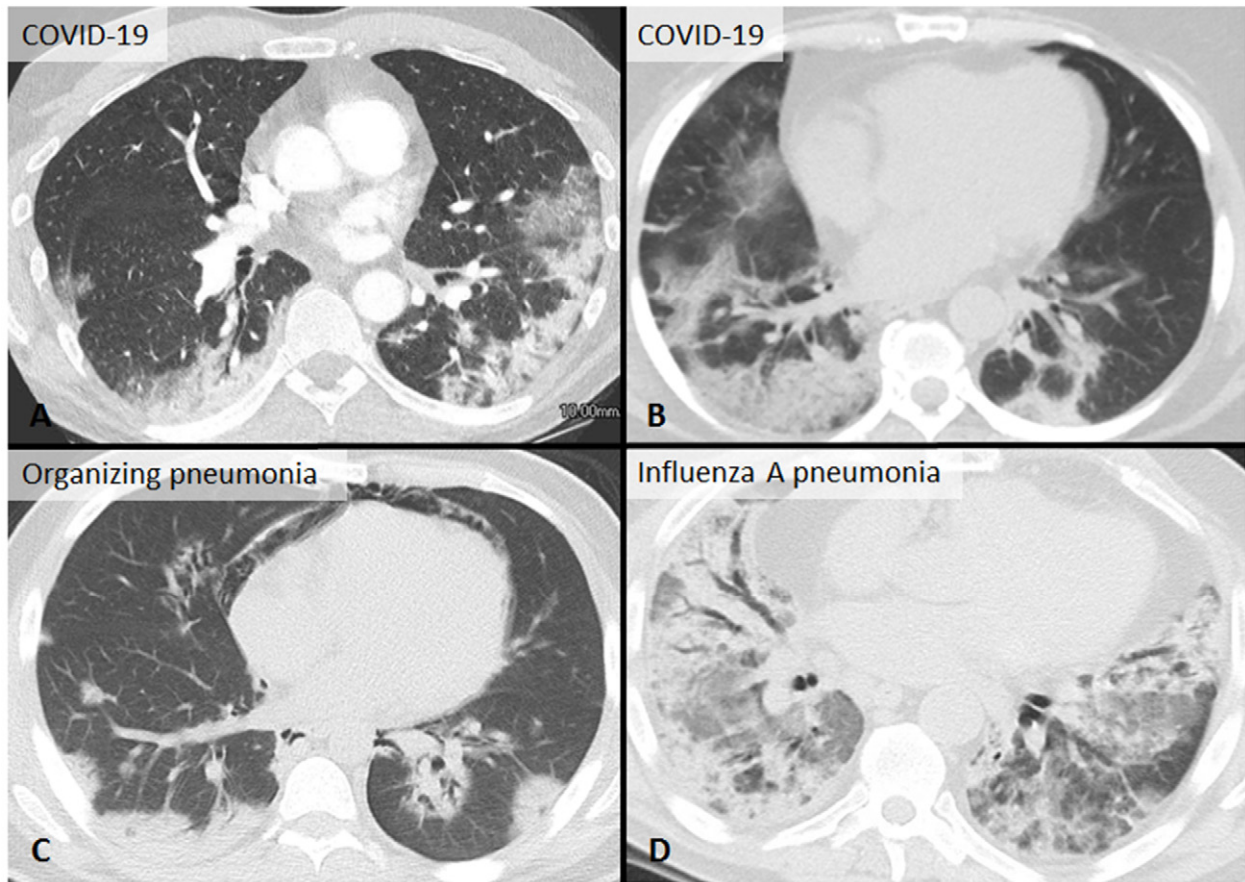

Figure 4: Typical CT imaging features for COVID-19 and other diseases with similar findings . Posterior, peripheral, and rounded GGO and consolidation in axial images of four patients; COVID-19 (A,B), organizing pneumonia secondary to dermatomyositis (C) and influenza A pneumonia (D). Organizing pneumonia and influenza pneumonia can be indistinguishable from COVID-19 by CT.

Routine screening CT for diagnosis or exclusion of COVID-19 is currently not recommended by most professional organizations or the US Centers for Disease Control and Prevention.

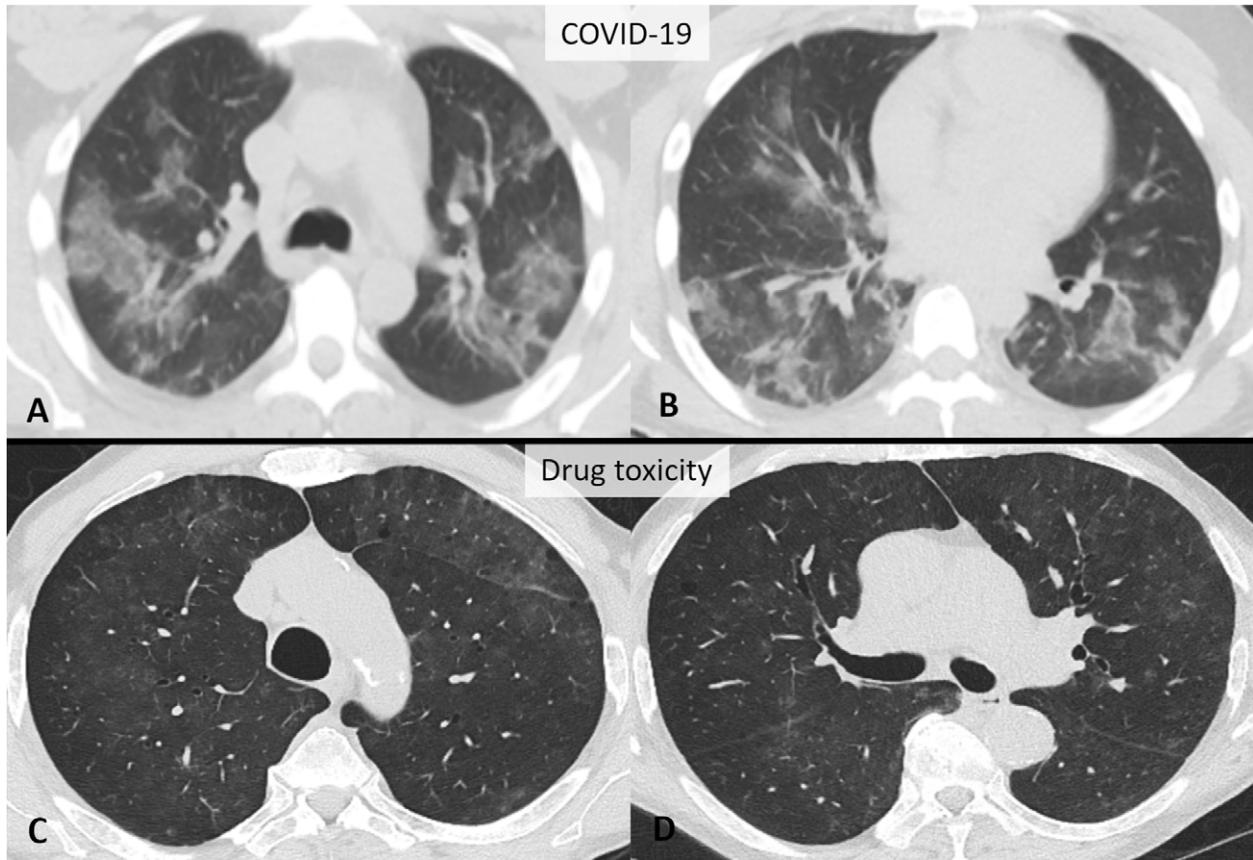

Figure 5: Indeterminate CT imaging features for COVID-19. Unenhanced axial images in two patients showing patchy GGO with nonrounded morphology and no specific distribution, in a case of COVID-19 pneumonia (A,B) and acute lung injury from presumed drug toxicity (C,D).

Routine screening CT for diagnosis or exclusion of COVID-19 is currently not recommended by most professional organizations or the US Centers for Disease Control and Prevention.

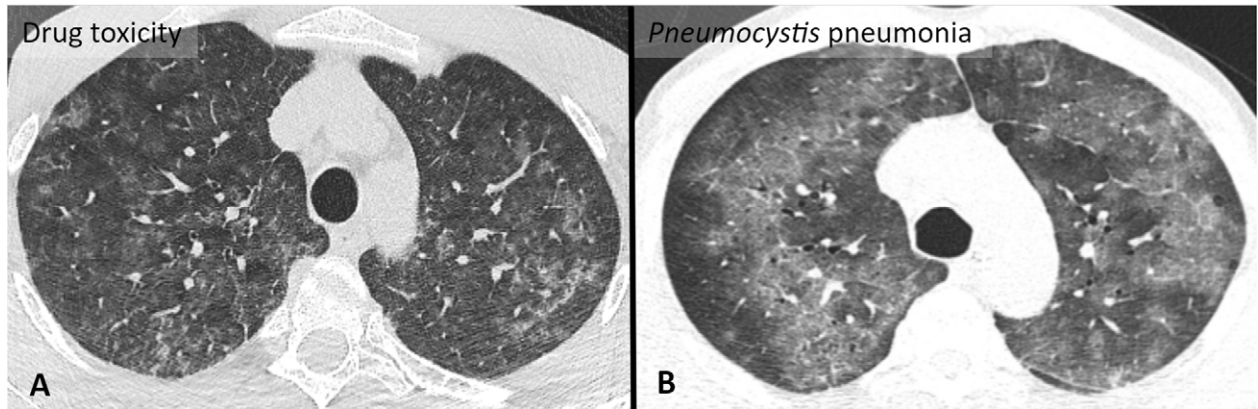

Figure 6: Indeterminate CT imaging features for COVID-19. Widespread GGO with nonrounded morphology and no specific distribution in unenhanced axial images from two different patients secondary to acute lung injury from presumed drug toxicity (A) and *Pneumocystis pneumonia* (B).

Routine screening CT for diagnosis or exclusion of COVID-19 is currently not recommended by most professional organizations or the US Centers for Disease Control and Prevention.

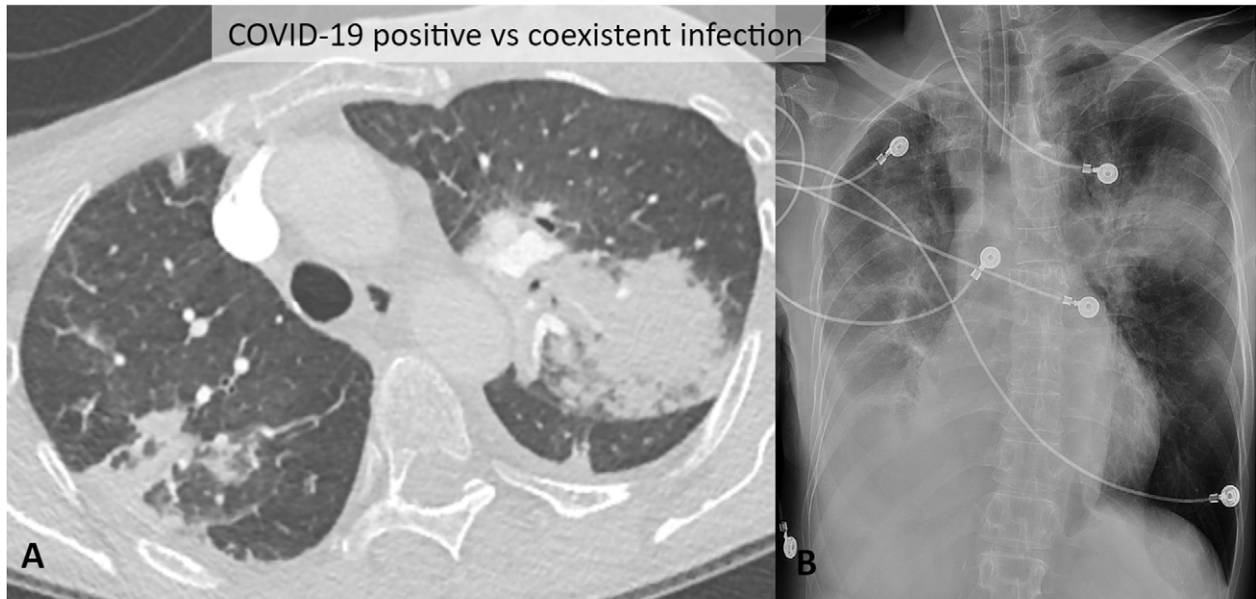

Figure 7: Atypical CT imaging features for COVID-19. Contrast-enhanced axial CT image (A) and frontal chest radiograph (B) showing segmental consolidation without significant GGO. Although this patient tested positive for COVID-19, the imaging features are not typical and could represent pneumonia related to COVID-19 or a secondary infectious process.

Routine screening CT for diagnosis or exclusion of COVID-19 is currently not recommended by most professional organizations or the US Centers for Disease Control and Prevention.

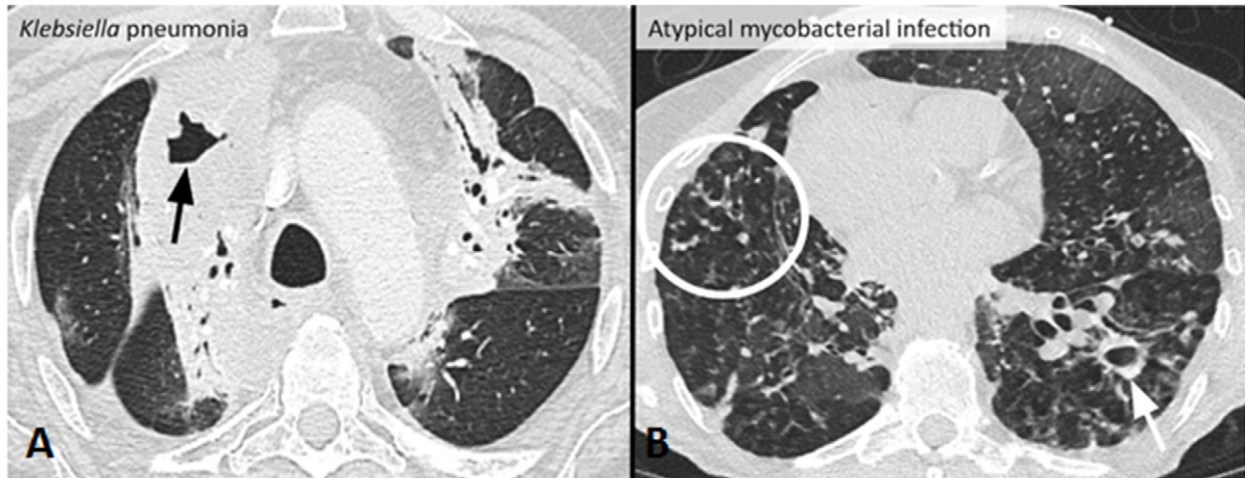

Figure 8: Atypical CT imaging features for COVID-19. Axial images of the lungs of two patients showing cavitation (*arrow*) in *Klebsiella pneumonia* (A) and tree and bud opacities (*circle*) and a cavity (*arrow*) in nontuberculous mycobacterial infection (B).

Routine screening CT for diagnosis or exclusion of COVID-19 is currently not recommended by most professional organizations or the US Centers for Disease Control and Prevention.

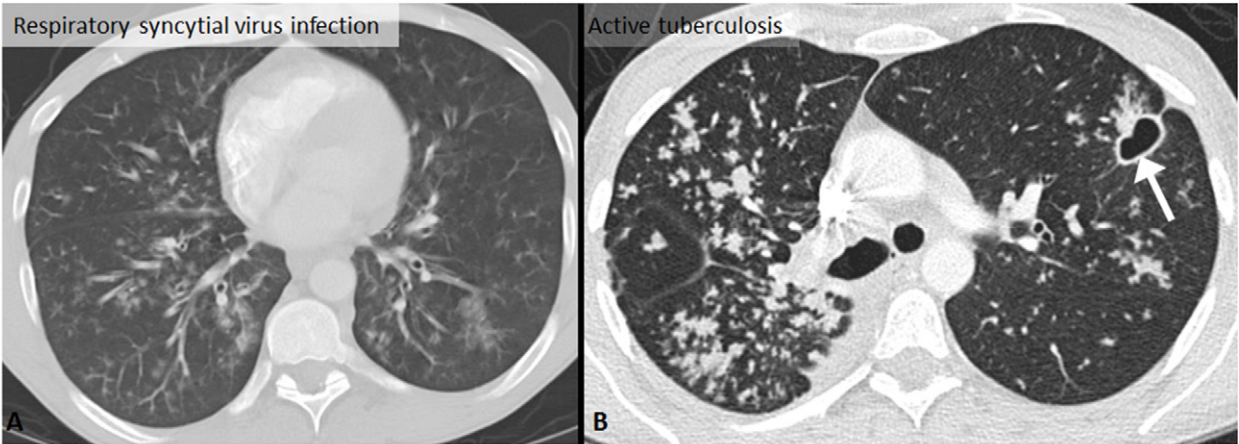

Figure 9: Atypical CT imaging features for COVID-19. Axial CT images from two different patients showing tree-in-bud opacities and centrilobular nodules, caused by respiratory syncytial virus (A) and active tuberculosis (B). A small cavity (*arrow*) is also present in (B)

Routine screening CT for diagnosis or exclusion of COVID-19 is currently not recommended by most professional organizations or the US Centers for Disease Control and Prevention.